Searching for Clues
on OCT Images

SPECTRALIS®

Basics of OCT Image Interpretation

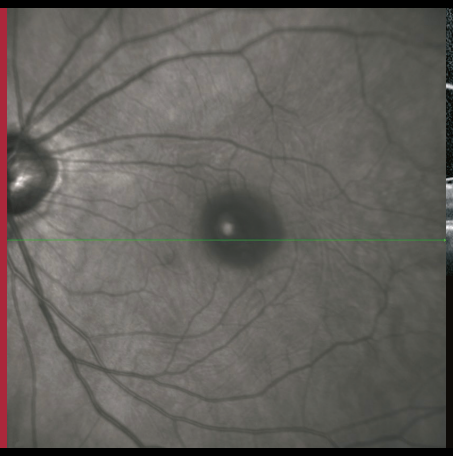

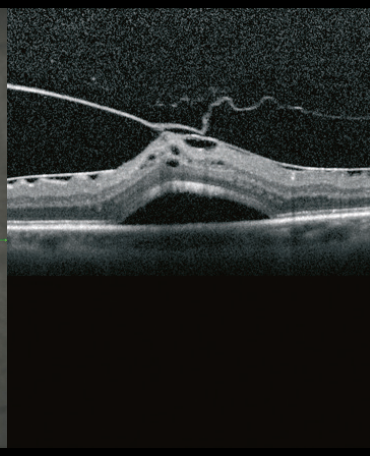

HEIDELBERG ENGINEERING ACADEMY

Retinal Layers

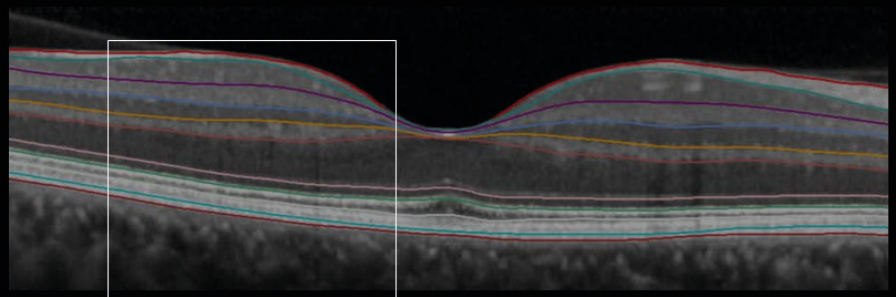

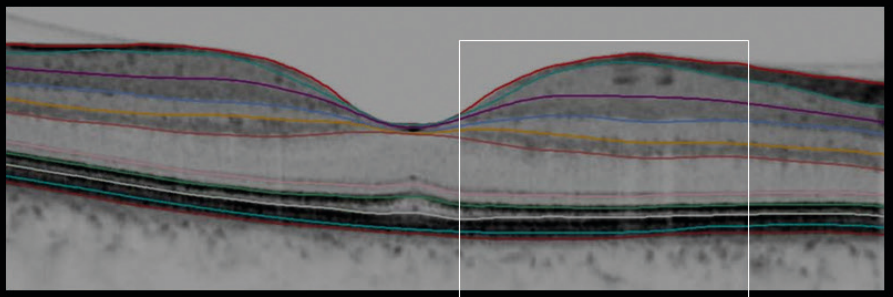

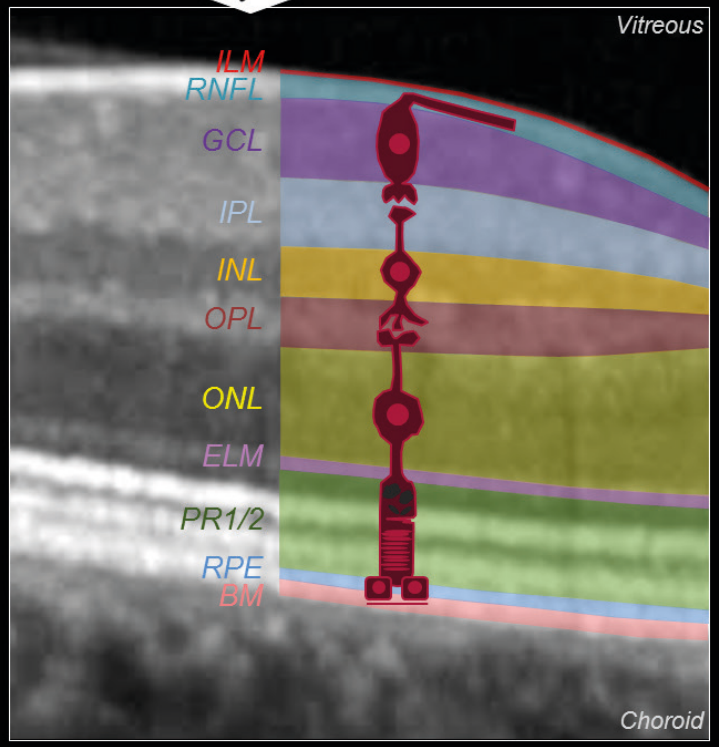
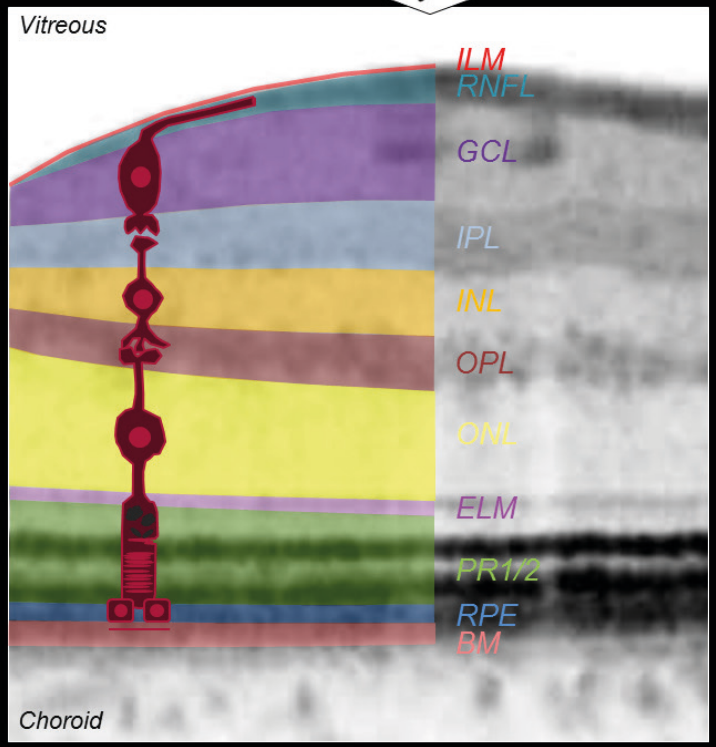
Retinal Layers	
Abbr.	**Name**
ILM	Internal Limiting Membrane
RNFL	Retinal Nerve Fiber Layer
GCL	Ganglion Cell Layer
IPL	Inner Plexiform Layer
INL	Inner Nuclear Layer
OPL	Outer Plexiform Layer
ONL	Outer Nuclear Layer
ELM	External Limiting Membrane
PR1/2	Photoreceptor Layers
RPE	Retinal Pigment Epithelium
BM	Bruch's Membrane