



ANTERION[®]

Multimodal Imaging Platform
Optimized for the Anterior Segment

■ HEIDELBERG
ENGINEERING ■



The multimodal functionality you need

The image quality you expect



Imaging App

- Anterior chamber and angle imaging
- Corneal and scleral imaging
- Visualization of the lens and both surfaces
- Customizable scan patterns
- Peripheral imaging



The expandable design you want (optional)



Cornea App

- Corneal topography
- Corneal tomography
- Pachymetry
- Total corneal power
- Corneal wavefront analysis
- Corneal differential maps
- Progression analysis
- Ectasia View with SCORE analyzer
- Epithelial Thickness Module



Cataract App

- Axial length
- Lens thickness
- Aqueous depth
- Central corneal thickness
- Anterior axial curvature
- Total corneal power
- Total corneal wavefront
- Spheric and toric IOL calculator
- Formulas:
 - SRK/T
 - Haigis
 - Holladay I
 - Hoffer[®] Q
 - Barrett formulas (Universal II, Toric, True-K, True-K Toric)
- Import options for IOL database
- OKULIX ray tracing



Metrics App

- Anterior chamber angle assessment
- 360° graphs of angle parameters
- Anterior chamber volume
- Lens vault
- Lens thickness
- Free-hand measurements
- Automatic scleral spur detection

Experience confident diagnostics and workflow optimization

- Visually confirm all measurements with exceptionally clear swept-source OCT images.
- Increase efficiency and save space with a customizable, compact platform that meets your individual needs.
- Simplify the patient journey and transform your clinical workflow.
- Discover the speed and security of HEIDELBERG EYE EXPLORER HEYEX 2 image management.

Anterior segment anatomy

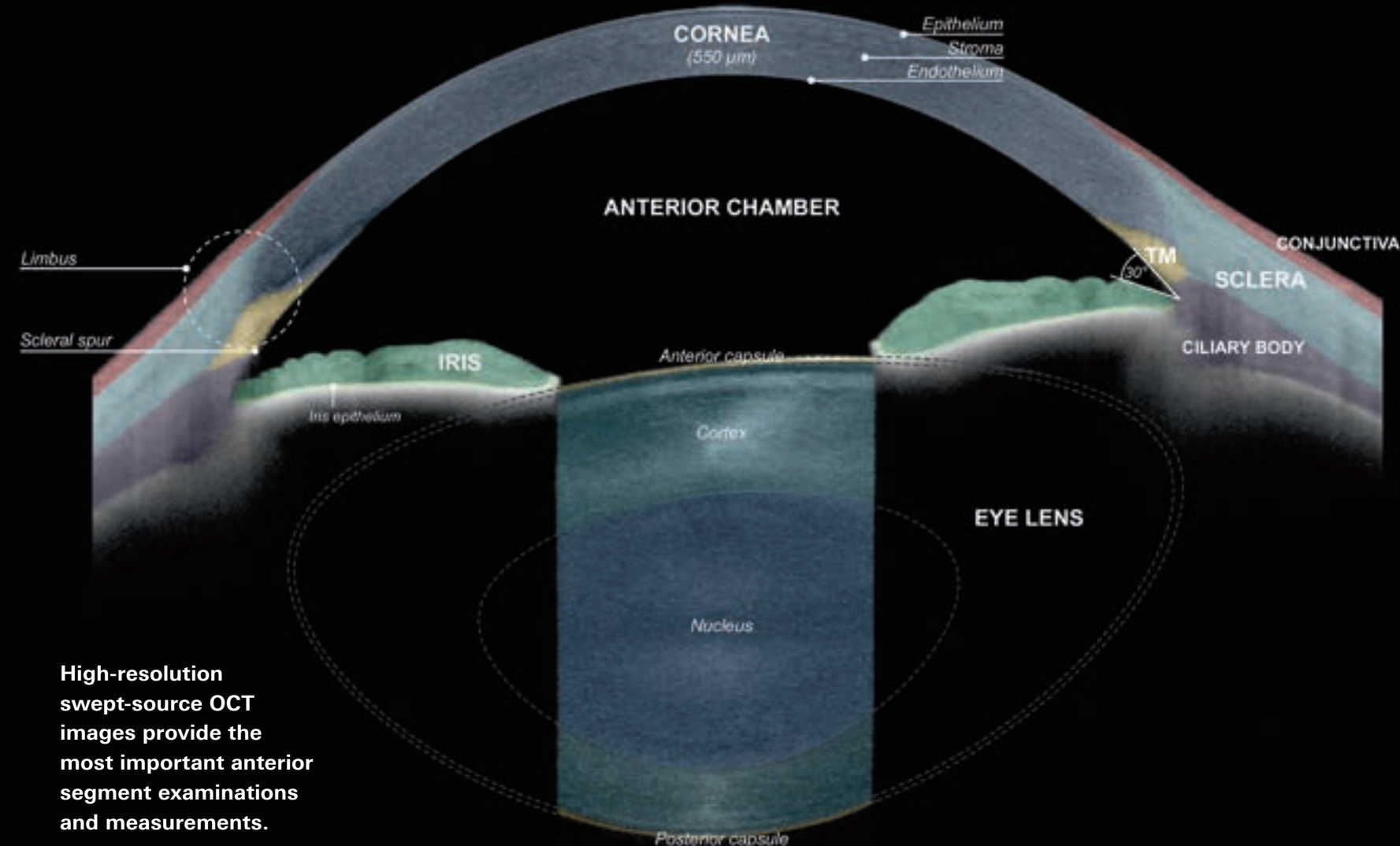

Imaging App – Enhance your clinical confidence

The Imaging App comes as standard. Visualize various anterior segment pathologies or surgical results, such as keratoplasty, implanted IOLs, and corneal rings.

A detailed visualization of the sclera, ciliary body, and rectus muscle assists you in the diagnosis and management of pathologies that impact these anatomical structures.



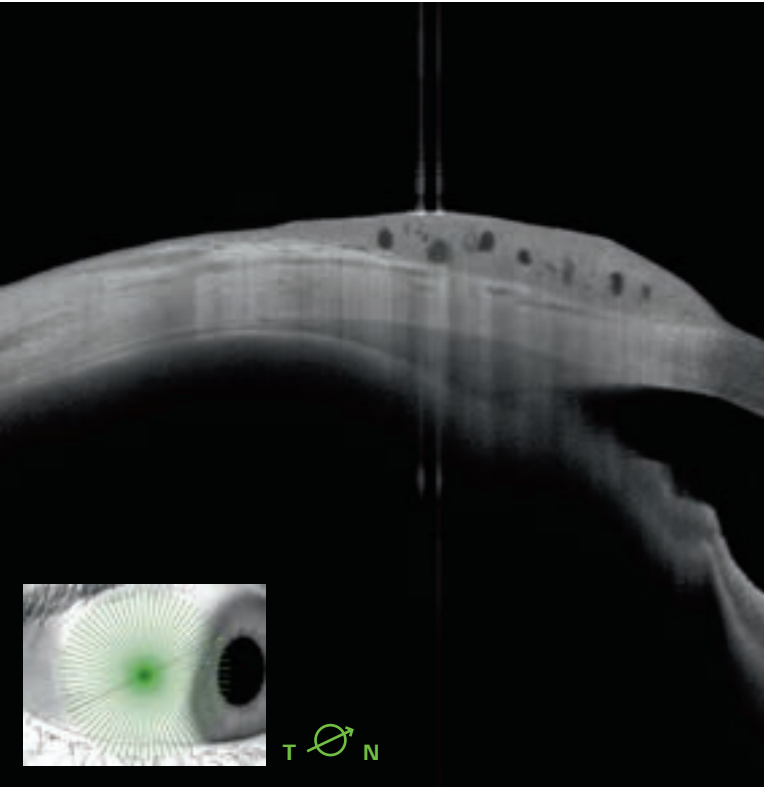

Conjunctival nevus (lateral fixation)
Image courtesy: Sacha Nahon-Esteve, MD, Nice, France

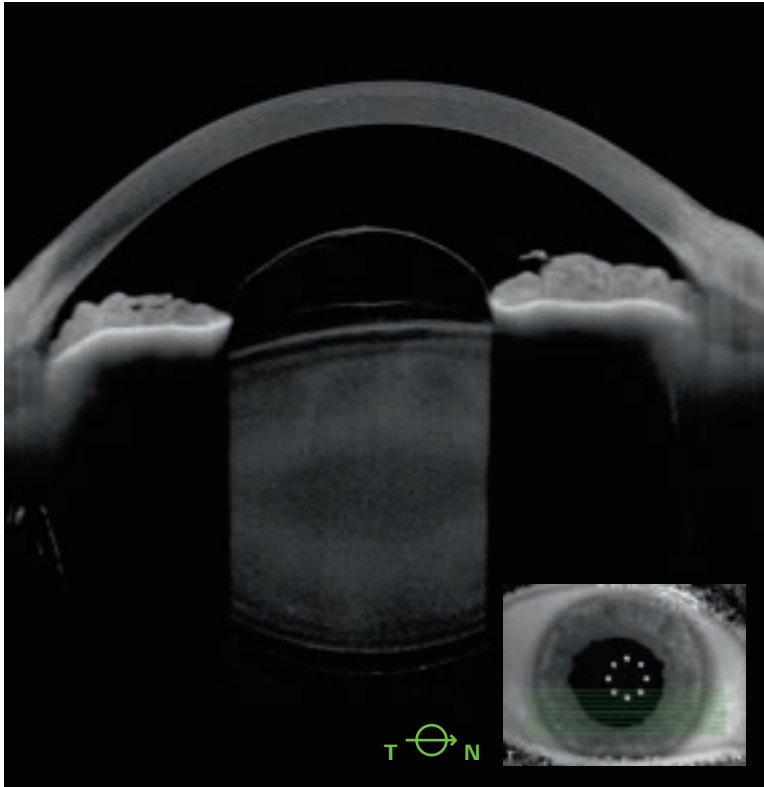

Post trauma, vitreous in the anterior chamber



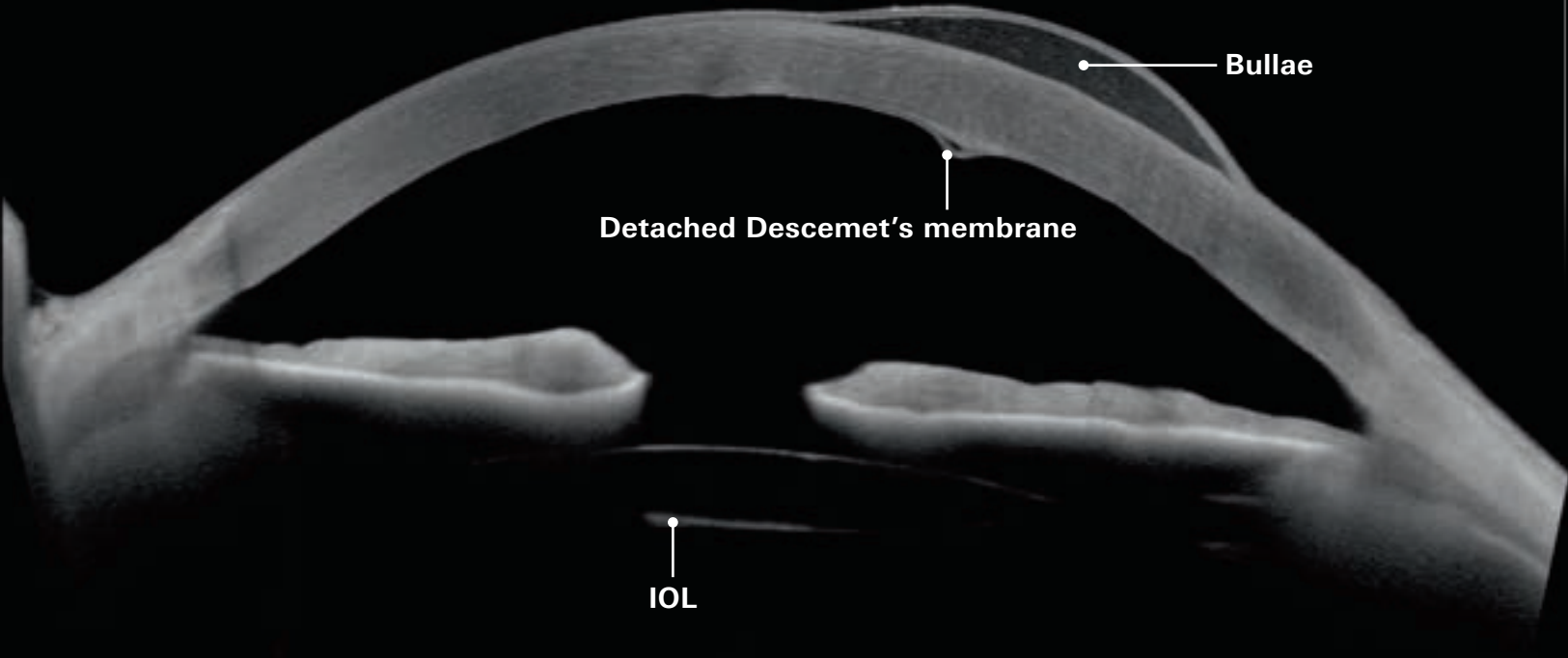

Bullae due to hydrops
Image courtesy: Kieren Darcy, MD, BM, MRCS(Eng), CertLRSE, RCOphth, MBA, Bristol, UK





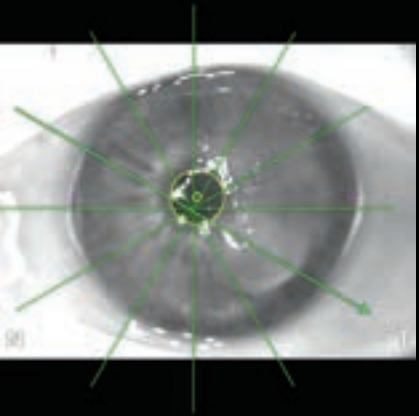

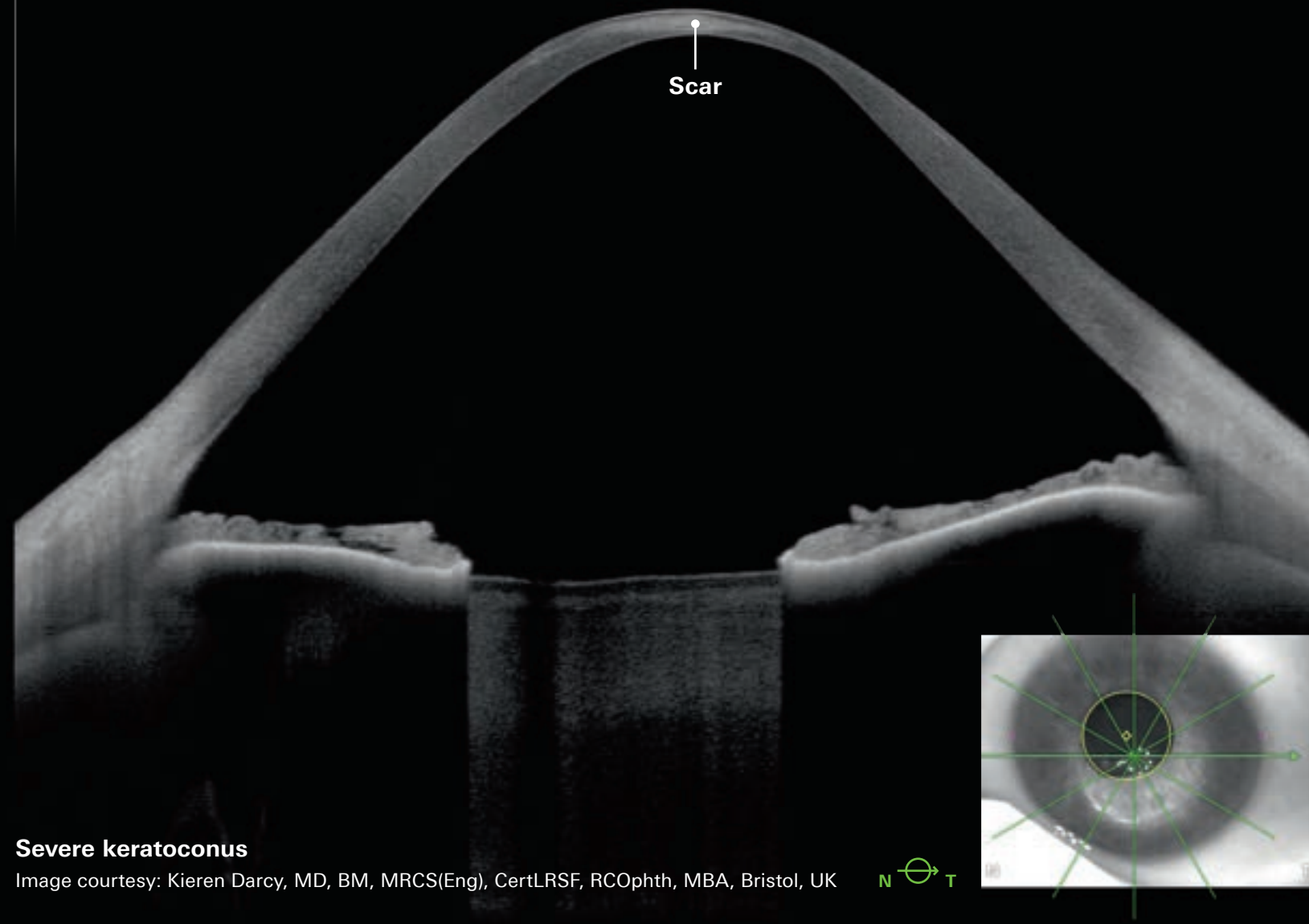

Severe keratoconus

Image courtesy: Kieren Darcy, MD, BM, MRCS(Eng), CertLRSE, RCOphth, MBA, Bristol, UK



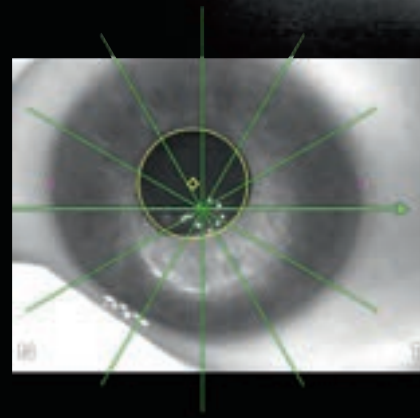

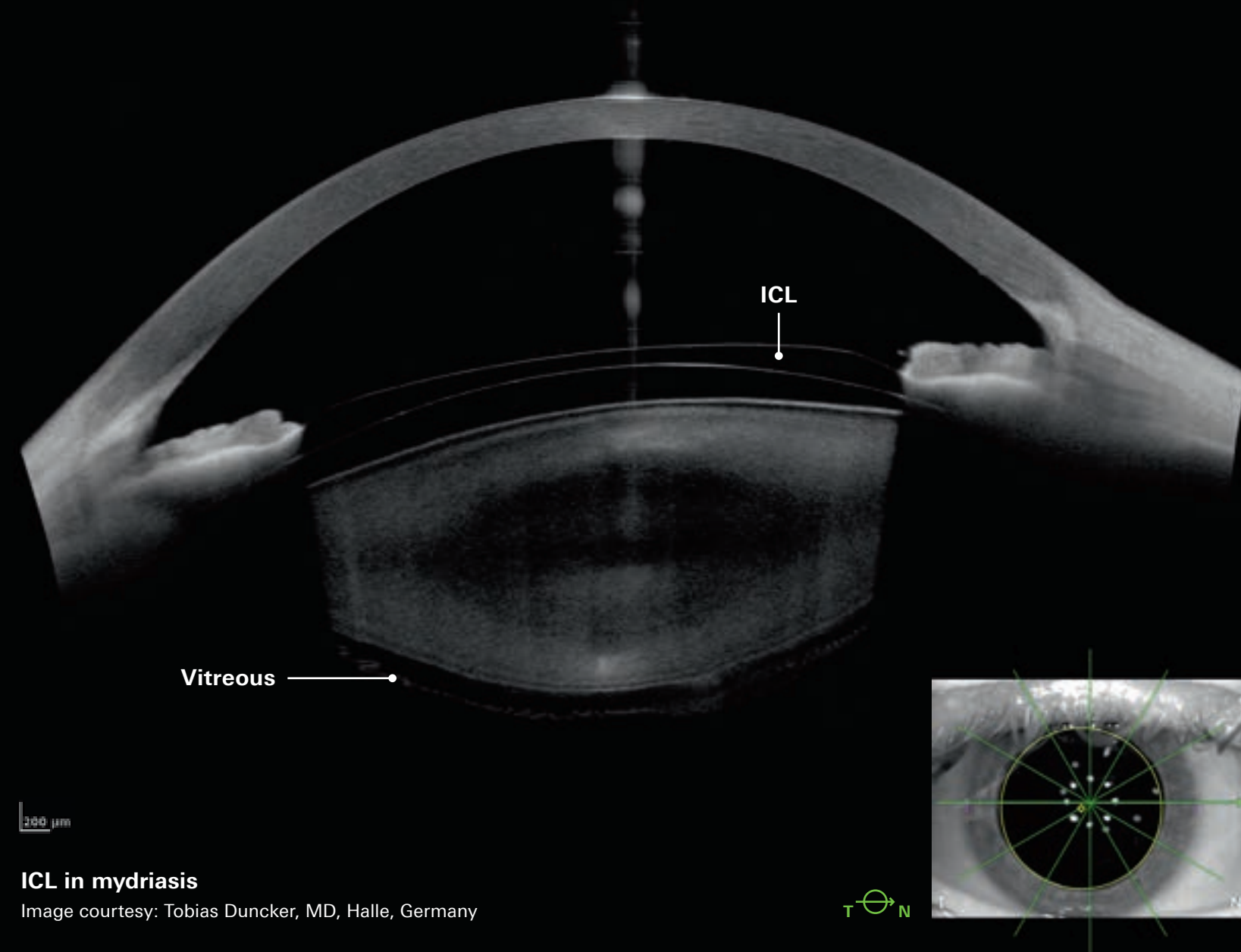

ICL in mydriasis

Image courtesy: Tobias Duncker, MD, Halle, Germany

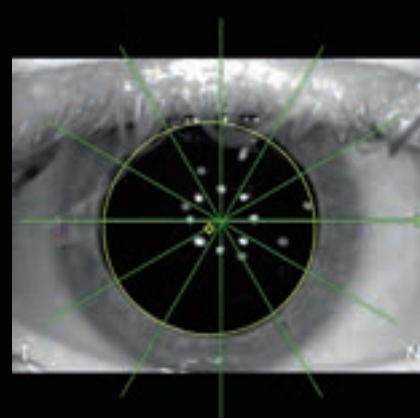

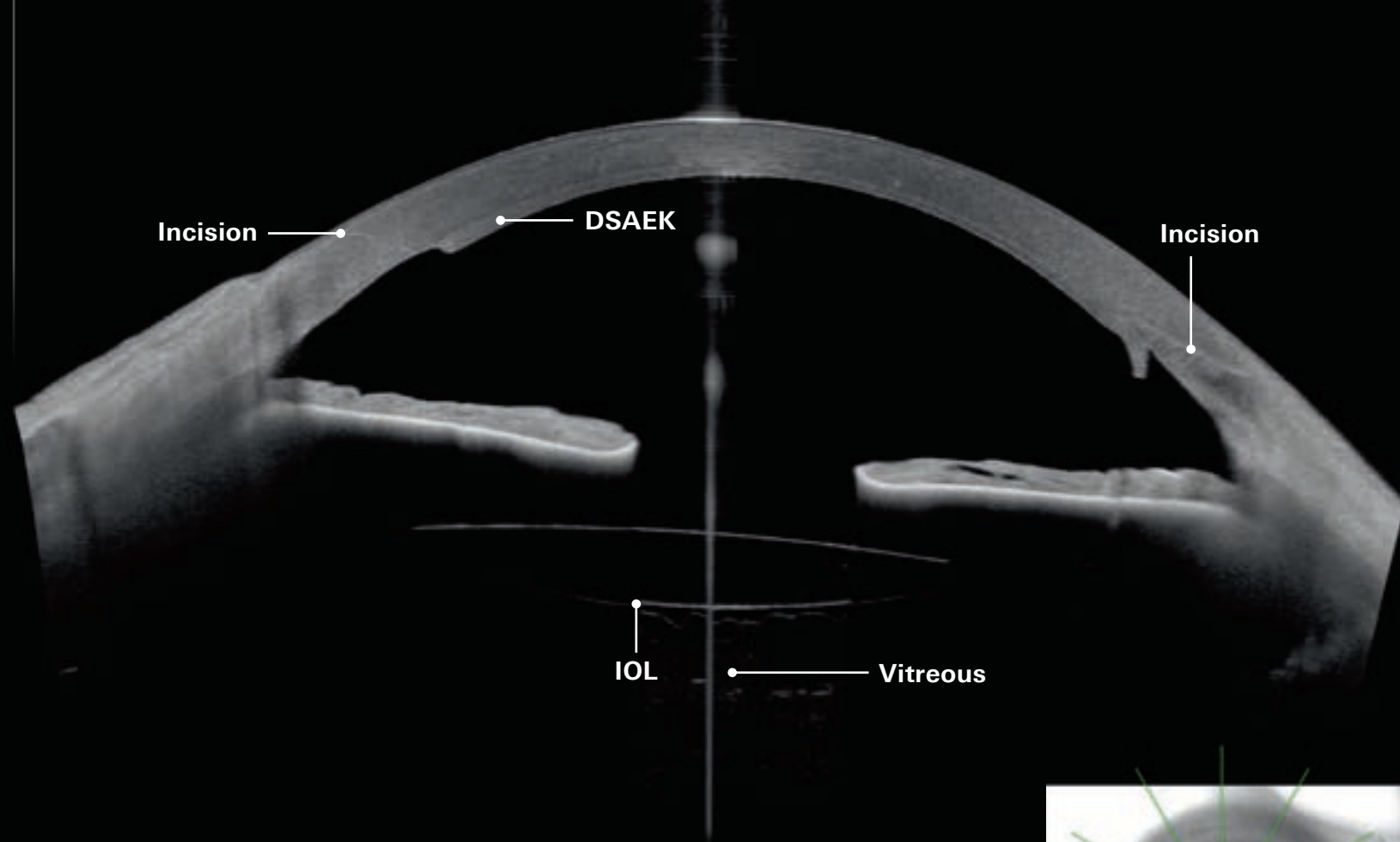

200 µm

Descemet's Stripping Automated Endothelial Keratoplasty (DSAEK)

Image courtesy: Kieren Darcy, MD, BM, MRCS(Eng), CertLRSF, RCOphth, MBA, Bristol, UK

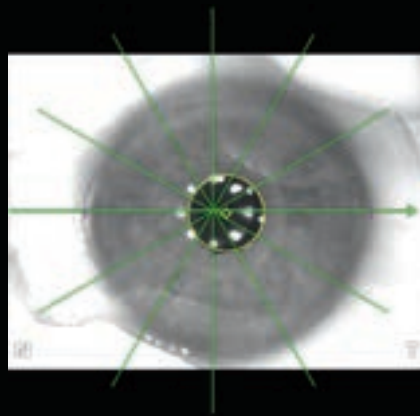

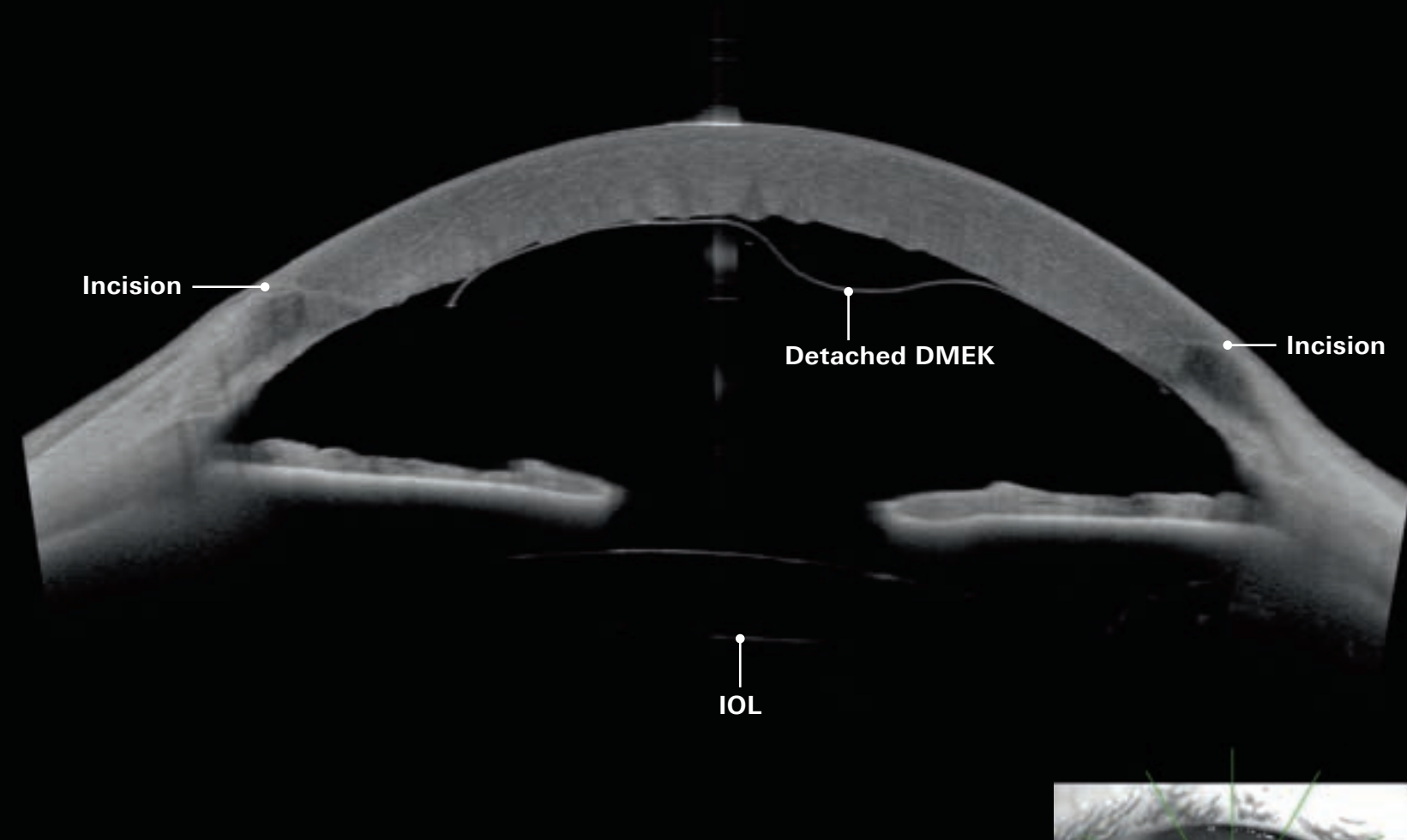

200 µm

Descemet's Membrane Endothelial Keratoplasty (DMEK)

Image courtesy: Tobias Duncker, MD, Halle, Germany

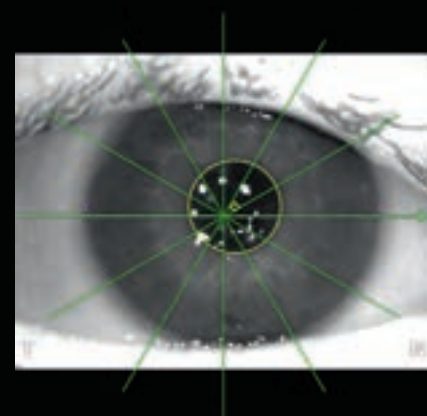

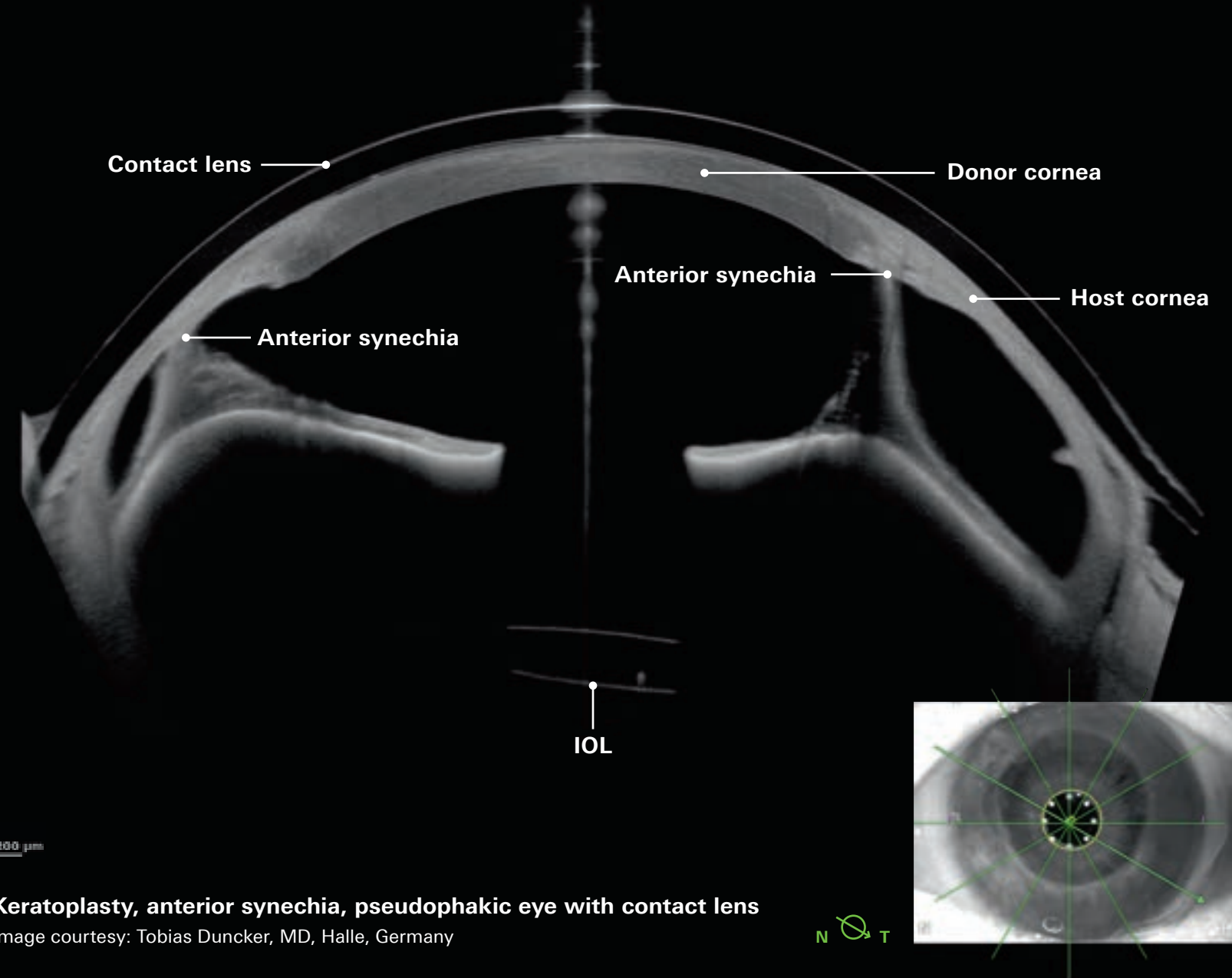

Keratoplasty, anterior synechia, pseudophakic eye with contact lens

Image courtesy: Tobias Duncker, MD, Halle, Germany

N T S

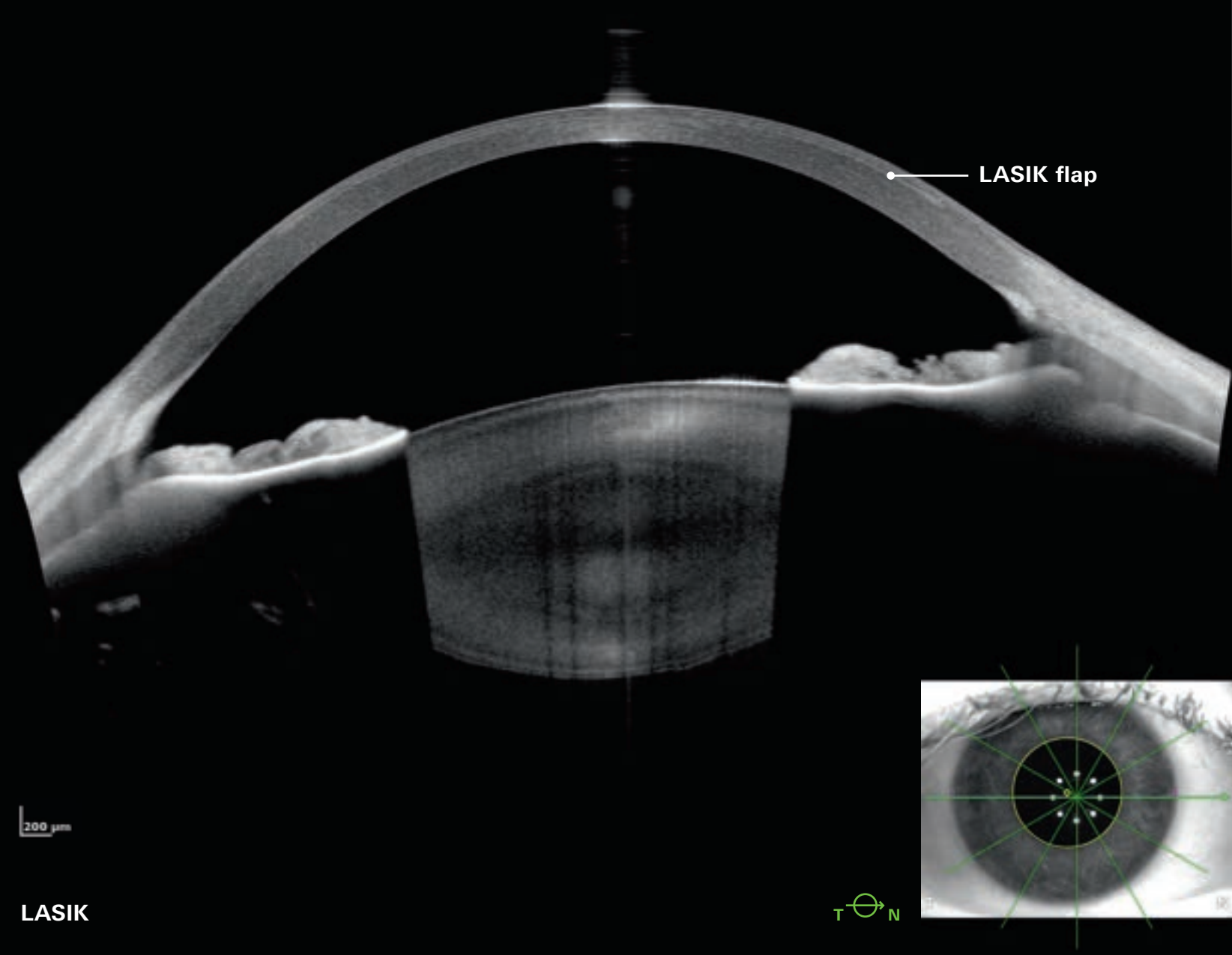

LASIK

T N S

Cornea App – Customized reports enhance your workflow

Anterior axial curvature



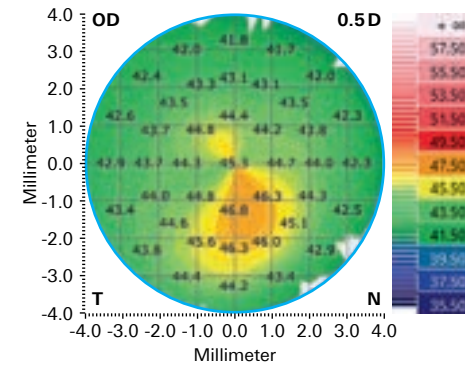

Anterior tangential curvature



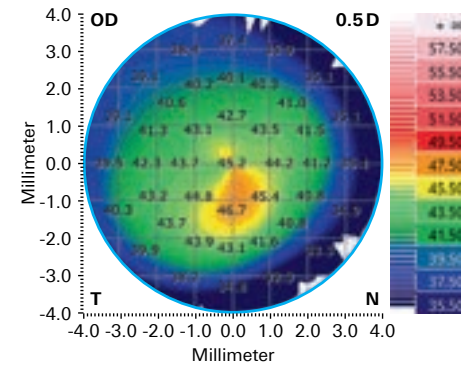

Pachymetry



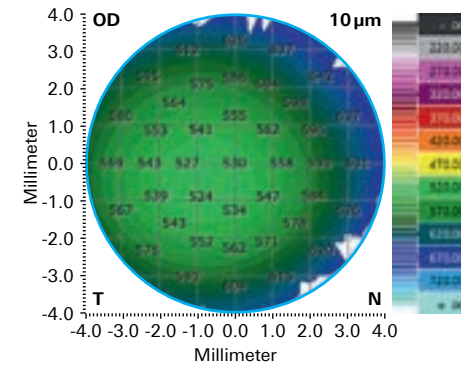

Posterior axial curvature



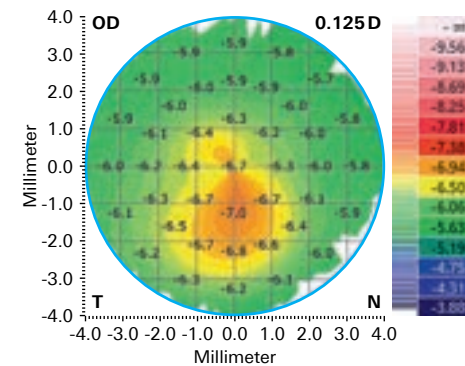

Posterior tangential curvature



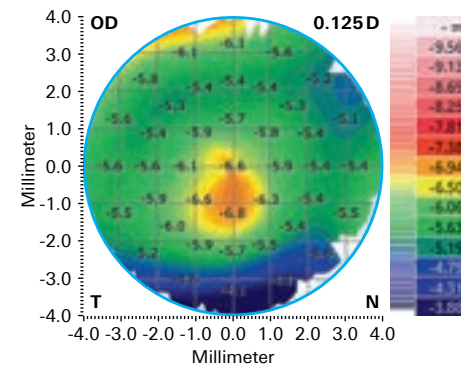

Total corneal power

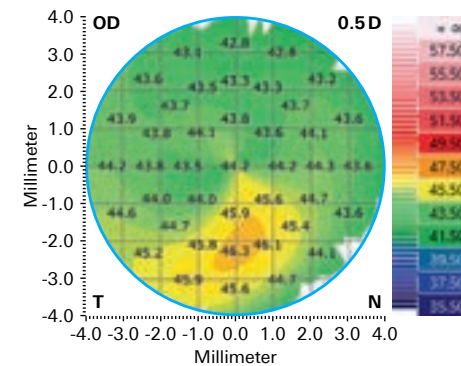

Keratoconus Multiview

Image courtesy: Oliver Findl, MD, MBA, FEBO, Vienna, Austria

Corneal maps correlate with camera and OCT images

Total corneal power map



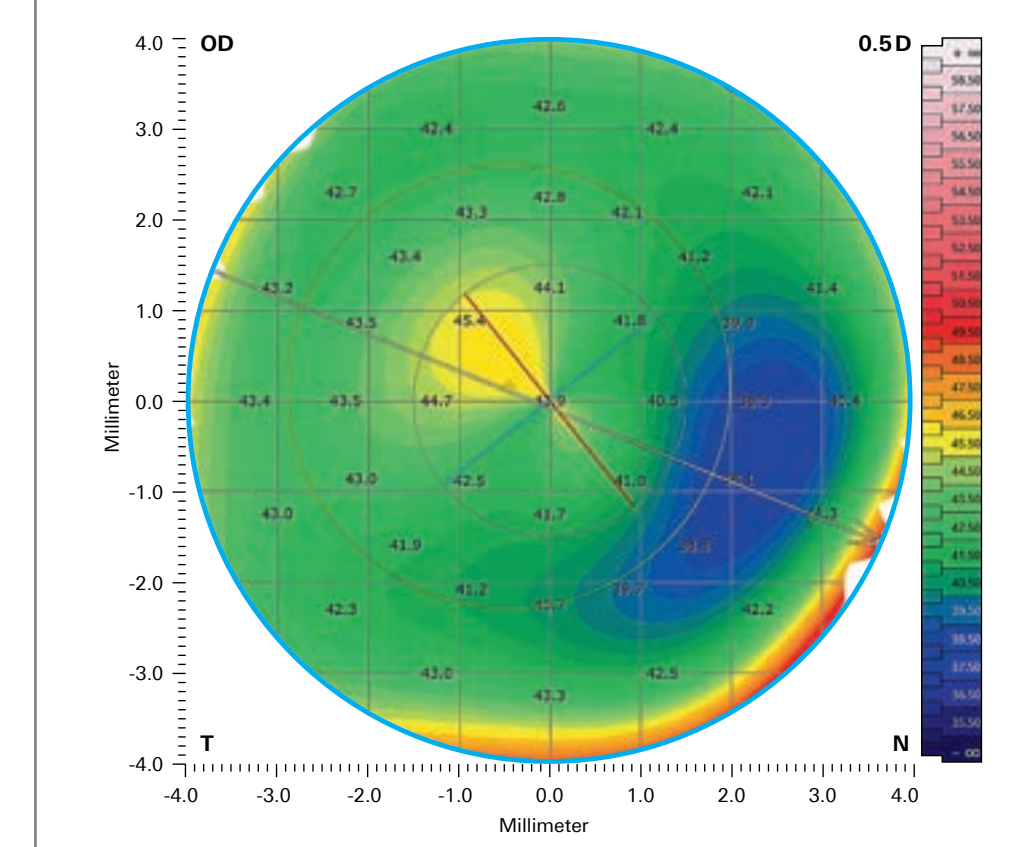

IR camera image



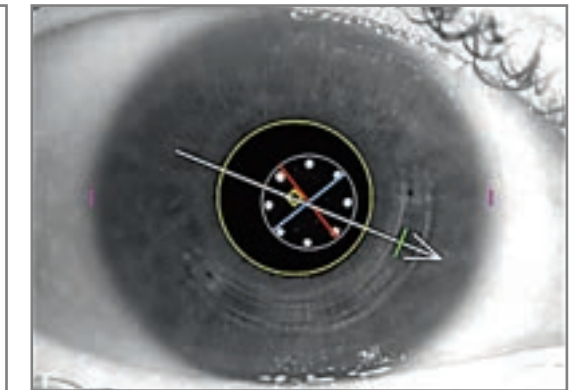

OCT cross-sectional scan

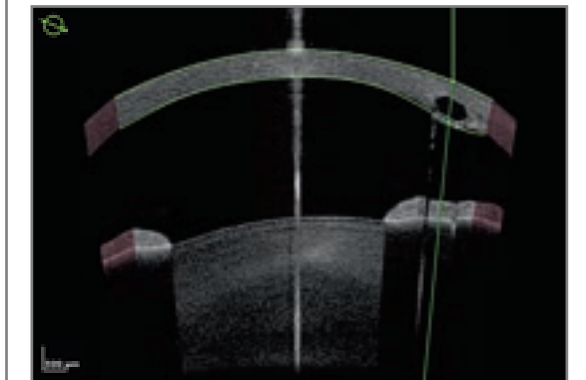

Intrastromal corneal ring segment

Image courtesy: Oliver Findl, MD, MBA, FEBO, Vienna, Austria

Visualize, measure and document progression

Examinations –
Total corneal
power map:



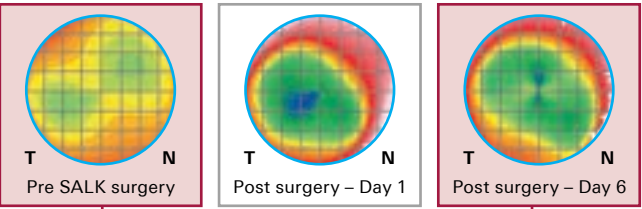

Baseline Pre SALK surgery



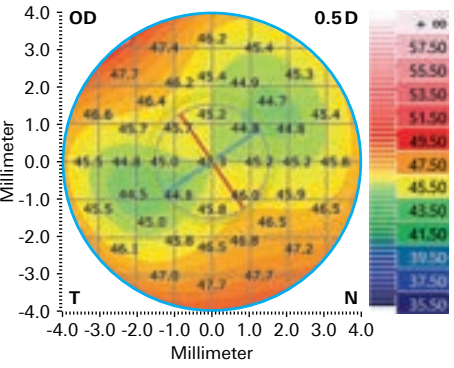

Follow-up Post surgery – Day 6



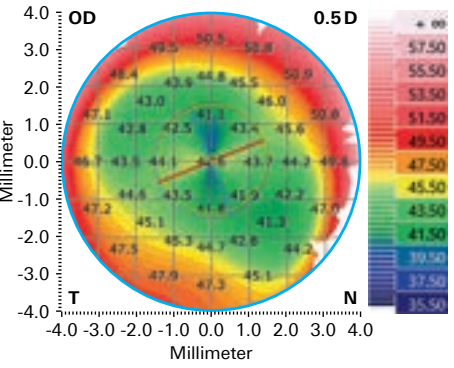

Follow-up – Baseline Difference



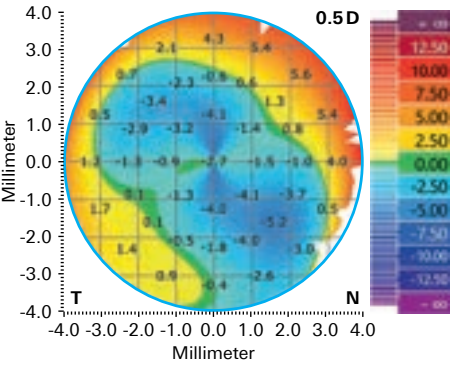

Trend analysis Total corneal power – K (average)



Superficial Anterior Lamellar Keratoplasty – SALK

Image courtesy: Kieren Darcy, MD, BM, MRCS(Eng), CertLRSF, RCOphth, MBA, Bristol, UK

Baseline – Pre SALK surgery



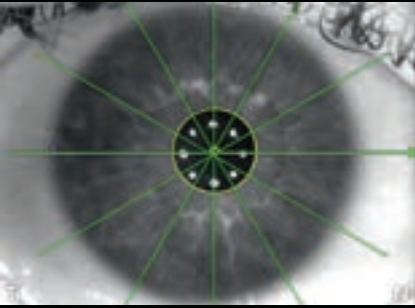

Follow-up – Day 6 –
Post SALK surgery

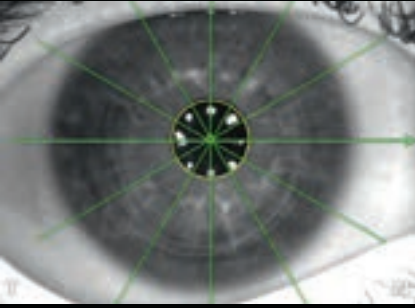

Confirm the reliability of your data using the Imaging App if clinically indicated

Image courtesy: Kieren Darcy, MD, BM, MRCS(Eng), CertLRSF, RCOphth, MBA, Bristol, UK

Cataract App – Confirm biometry on OCT images

Biometry OD



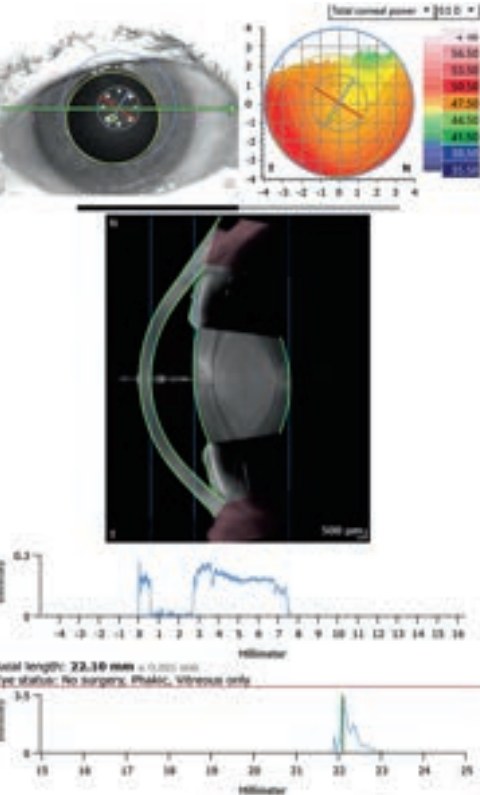

Biometry OS



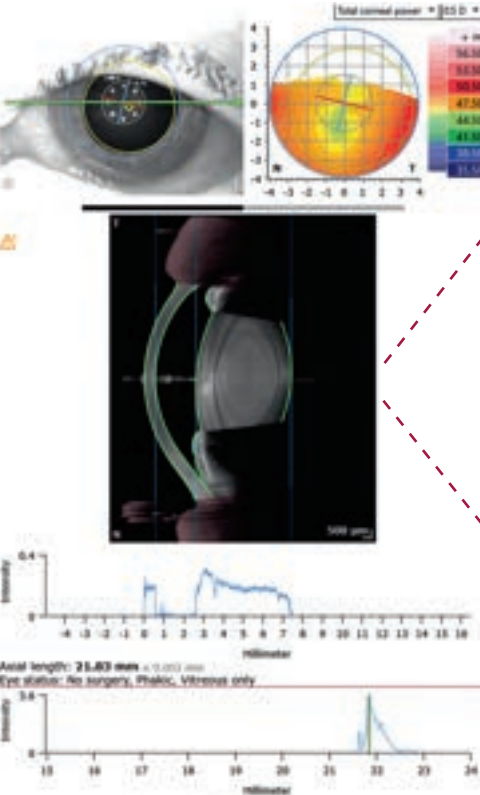

OCT cross-sectional scan OS



Conveniently compare the biometry data of both eyes. Optimize your clinical workflow using OCT images to visually confirm your biometry data. See what you measure and measure what you see – for more confidence.

Save time and streamline your workflow

Parameter tab

	OD	OS	OD - OS Difference
Anterior axial curvature (simulated)			
rk = 1.3375; 3 mm ring			
SimK average	47.37 D	46.47 D	0.70 D
SimK (steep)	47.48 D @ 134°	47.14 D @ 164°	
SimK (flat)	46.93 D @ 44°	45.82 D @ 74°	
Astigmatism (steep)	0.47 D @ 134°	1.32 D @ 164°	
Astigmatism (Steep)			
rk = 1.376; rsh=1.306; 3 mm ring			
Astigma. (total)	0.57 D @ 148°	1.82 D @ 167°	
Astigma. (posterior)	-0.36 D @ 91°	-0.35 D @ 91°	
Δ Ast. (anterior - total)	-0.11 D @ -14°	-0.49 D @ -3°	
Total corneal wavefront			
3 mm zone, pupil-centered			
Z ² spherical aberration	0.03 μm	n/a	n/a
RMS HOA	0.12 μm	n/a μm	n/a μm
Pachymetry			
OCT (vertex)	564 μm	534 μm	30 μm
Anterior segment			
AQD	3.18 mm	2.67 mm	0.11 mm
WTW	11.22 mm	11.15 mm	
Lens thickness	4.79 mm	4.78 mm	-0.01 mm
Pupil			
Pupil diameter	6.5 mm	6.4 mm	0.1 mm
Pupil center x/y (kappa)	-0.36/-0.68 mm	0.42/-0.31 mm	
Axial length			
Length	22.88±0.00 mm	21.83±0.00 mm	0.27 mm

Using the dedicated parameter tab, you can easily identify differences between the right and left eye. The integrated spherical and toric IOL calculator adds further convenience to your pre-operative routine and streamlines your workflow.

Spheric calculator OS

Eye status: No surgery, Phakic, Vitreous only	
Target refraction: 0.00 D	IOL database: Bausch & Lomb
Template: Custom	
Barrett Universal II	Hague
Bausch&Lomb EnVista TORIC (HXX)	Bausch&Lomb EnVista TORIC (HXX)
A-curve: 133.11 D; -0.50	A0: 1.465 A1: 0.485 A2: 0.190
IOL power	Residual refraction
22.71 (optimal)	0.00 (optimal)
24.50	-0.57
24.00	-0.21
23.50	0.15
23.00	-0.50
22.50	0.84
Barrett Universal II	Hague
Bausch&Lomb L161AO SoftPort	Bausch&Lomb L161AO SoftPort
A-curve: 134.57 D; 0.00	A0: 0.897 A1: 0.156 A2: 0.171
IOL power	Residual refraction
23.57 (optimal)	0.00 (optimal)
24.00	-0.68
23.50	-0.31
23.00	0.09
22.50	0.41
22.00	0.77

Toric calculator OS

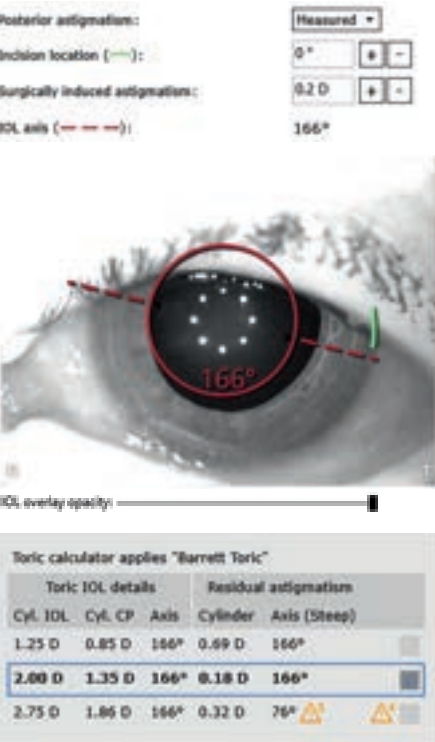

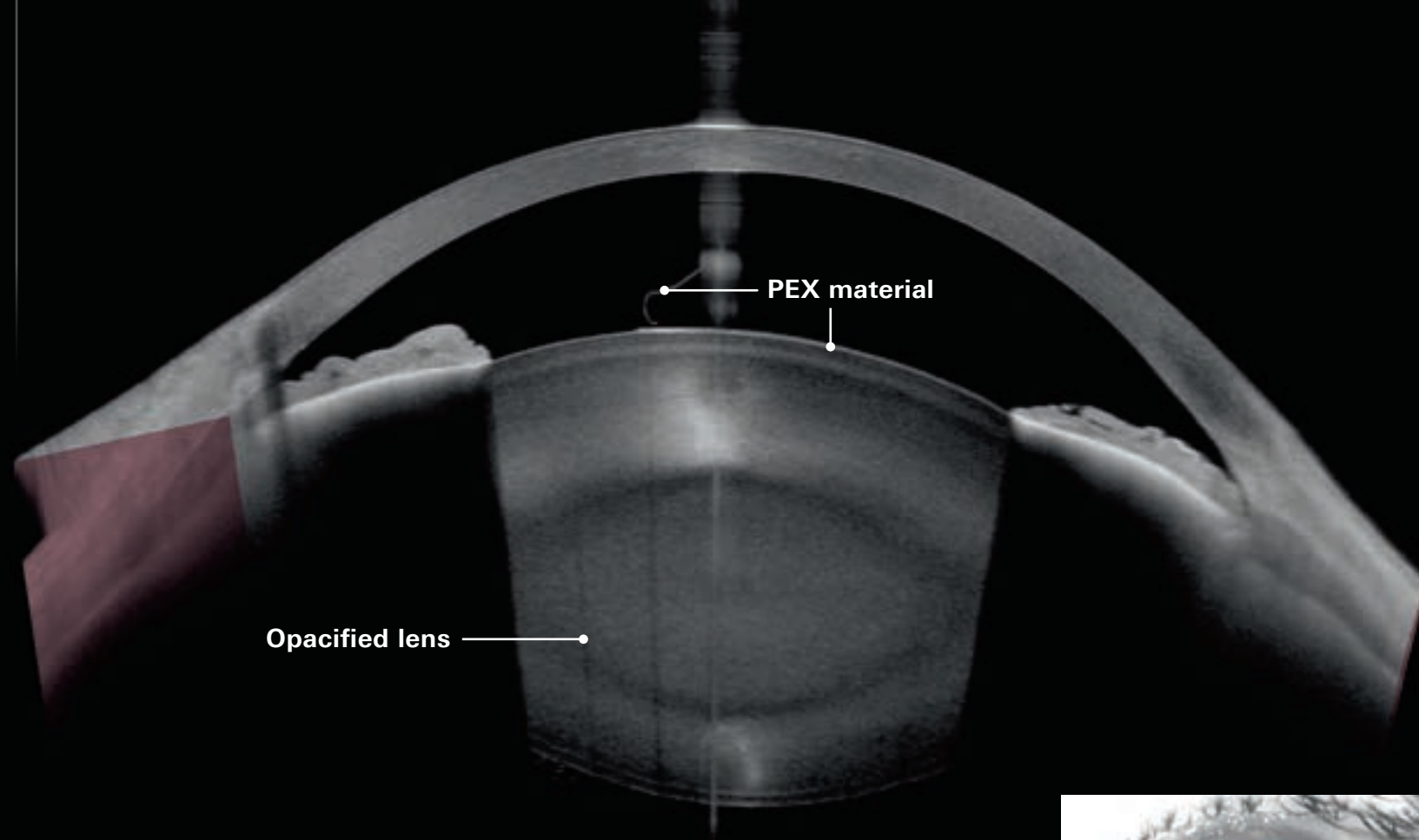

200 µm

Nuclear 3+ cataract with pseudoexfoliation syndrome (PEX)

Image courtesy: Oliver Findl, MD, MBA, FEBO, Vienna, Austria

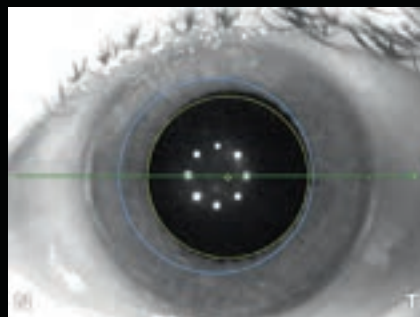

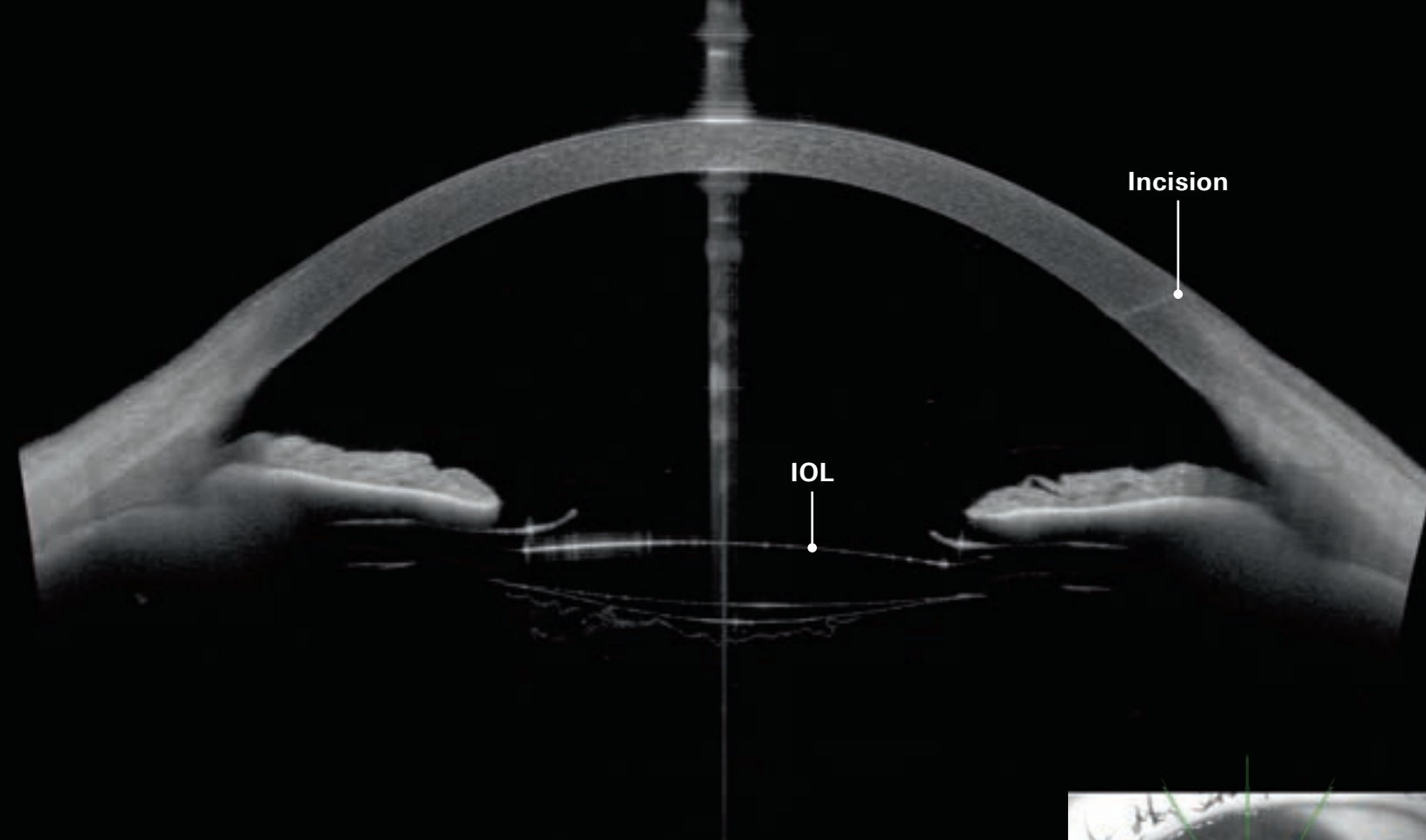

200 µm

Dilated pseudophakic eye, post cataract and capsulotomy

Confirm the reliability of your data using the Imaging App if clinically indicated.

Image courtesy: Ulrich Kellner, MD, Siegburg, Germany

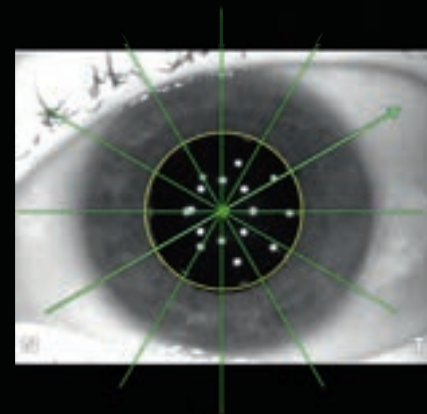

Metrics App – Measure what you see

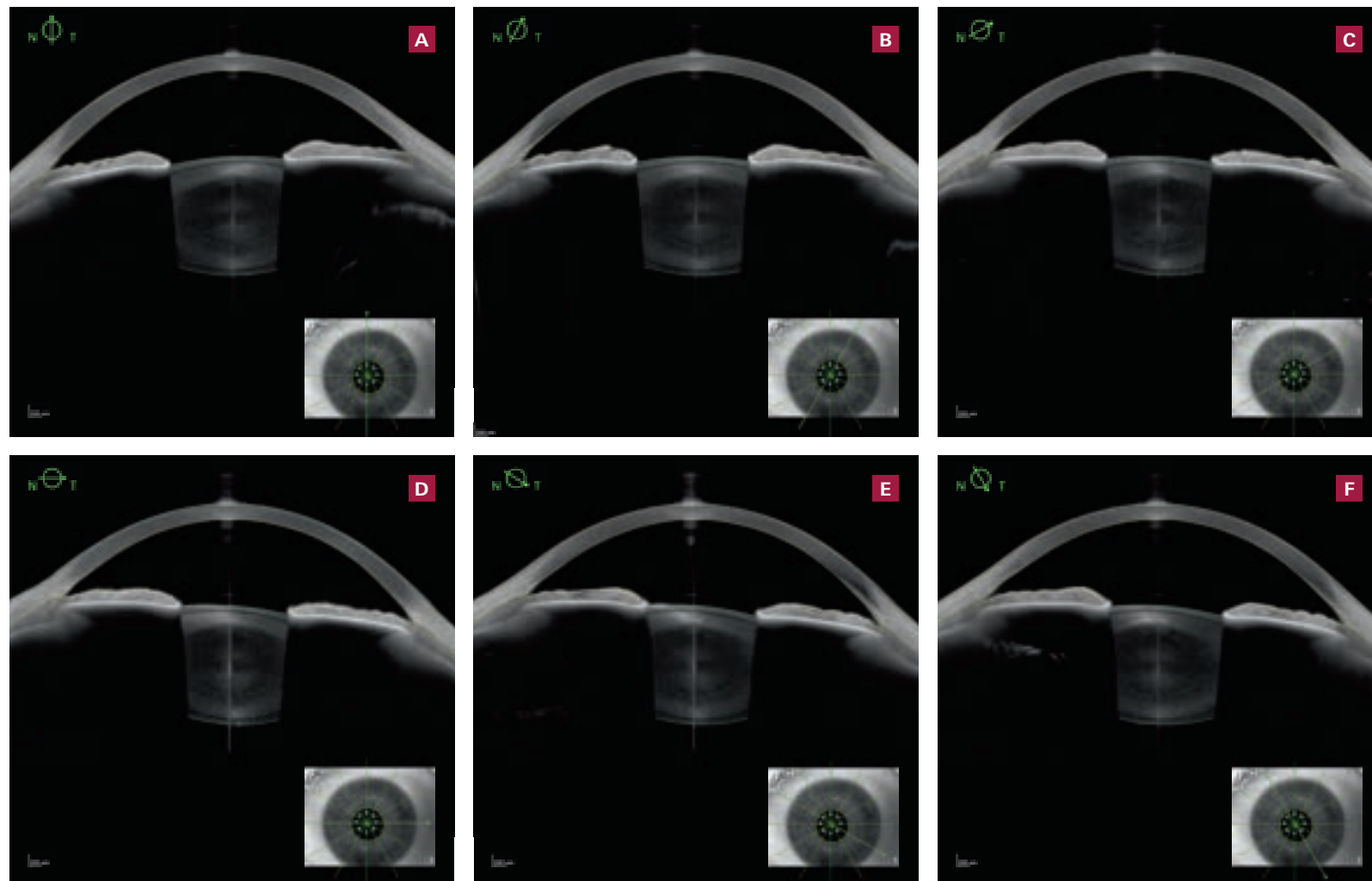

Anterior segment parameters at a glance

ACA 500



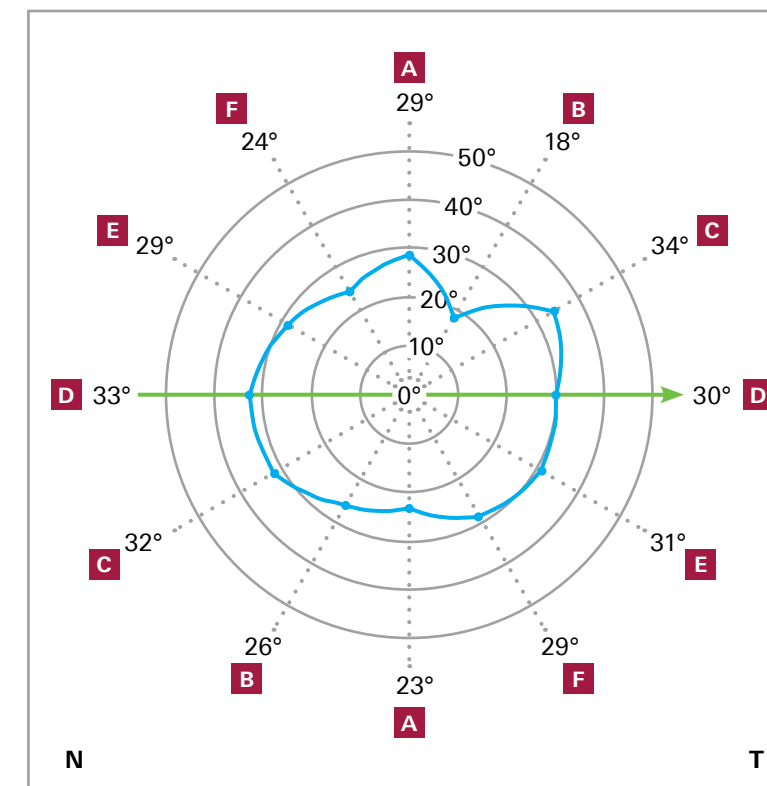

TISA 500



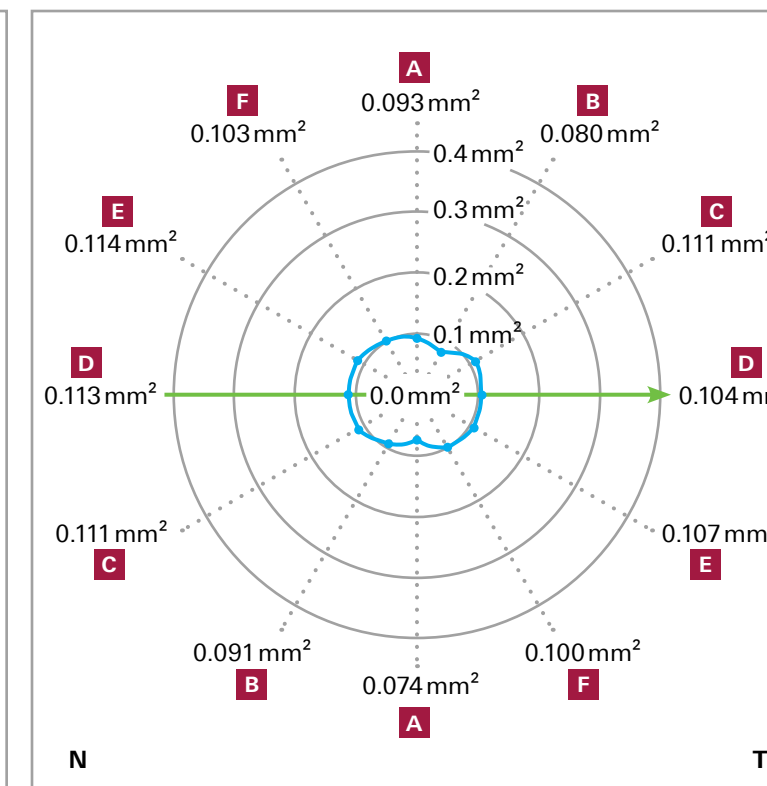

Benefit from anterior segment parameters at a glance using the 360° graphs to optimize your daily clinical routine. The Metrics App features the essential anterior chamber metrics such as aqueous depth, anterior chamber angles (ACA), angle opening distance (AOD), scleral spur angle (SSA), trabecular iris space area (TISA), ACA distance, spur-to-spur distance, central corneal thickness, and white-to-white.



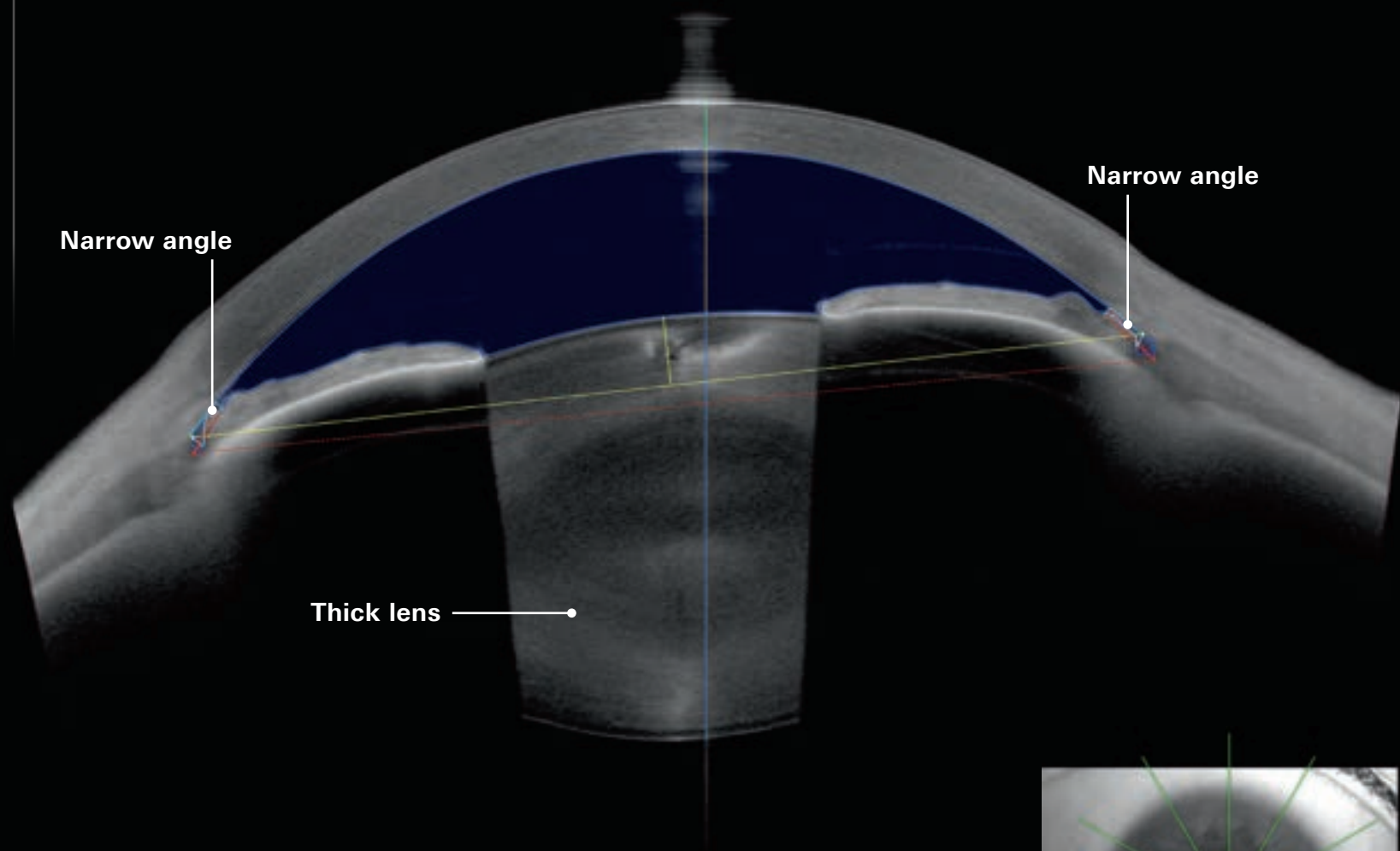

200 μ m

Narrow anterior chamber angles and thick lens

Image courtesy: Ulrich Kellner, MD, Siegburg, Germany



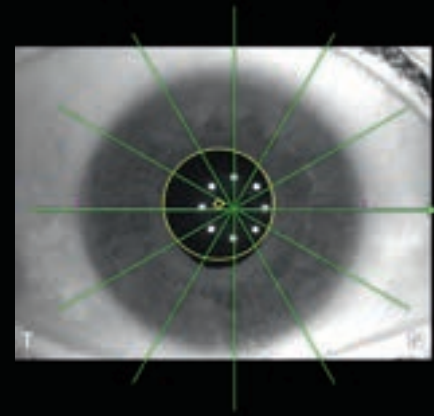

200 μ m

Open anterior chamber angles

Image courtesy: Ulrich Kellner, MD, Siegburg, Germany





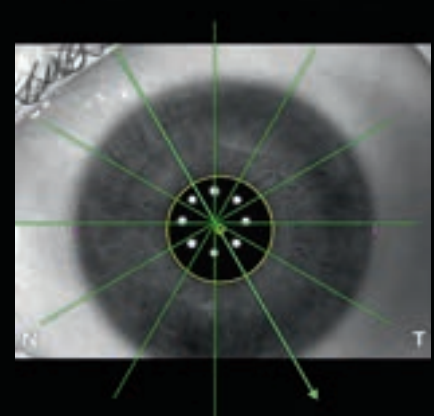

Headquarters

Heidelberg Engineering GmbH · Max-Jarecki-Str. 8 · 69115 Heidelberg · Germany
Tel. +49 6221 64630 · Fax +49 6221 646362

AUS

Heidelberg Engineering Pty Ltd · Suite E5, 63 - 85 Turner St · Port Melbourne VIC 3207
Tel. +61 396 392 125 · Fax +61 396 392 127

CH

Heidelberg Engineering Schweiz GmbH · Schulstrasse 161 · 8105 Regensdorf
Tel. +41 44 8887 020 · Fax +41 44 8887 024

FIN

Heidelberg Engineering GmbH · Luomannotko 6 · 02200 Espoo
Tel. +358 505 226 963

UK

Heidelberg Engineering Ltd. · 55 Marlowes · Hemel Hempstead · Hertfordshire HP1 1LE
Tel. +44 1442 502 330 · Fax +44 1442 242 386

www.HeidelbergEngineering.com