Netzhautschichten

Handout

Vaskulatur

Schematisch



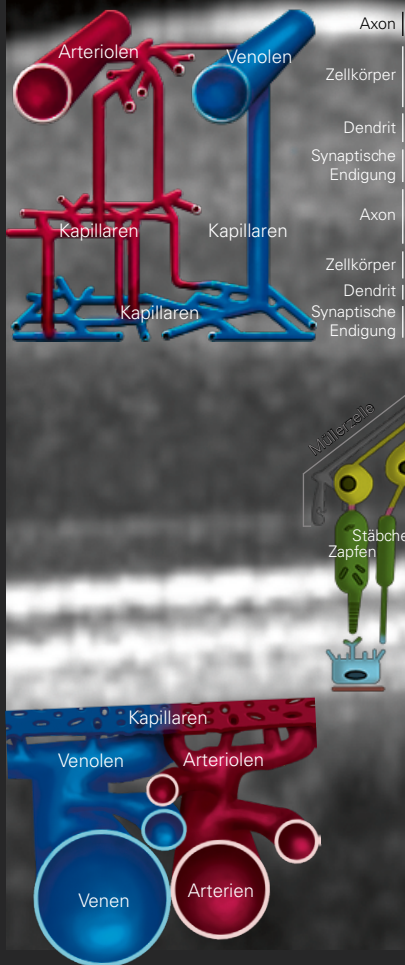

Retinale Zellen

Schematisch



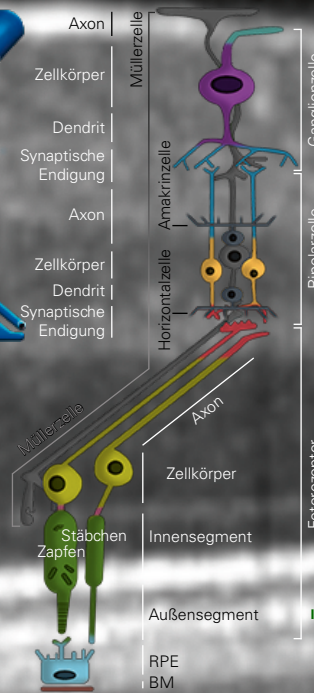

Netzhautschichten

Namen und Abkürzungen

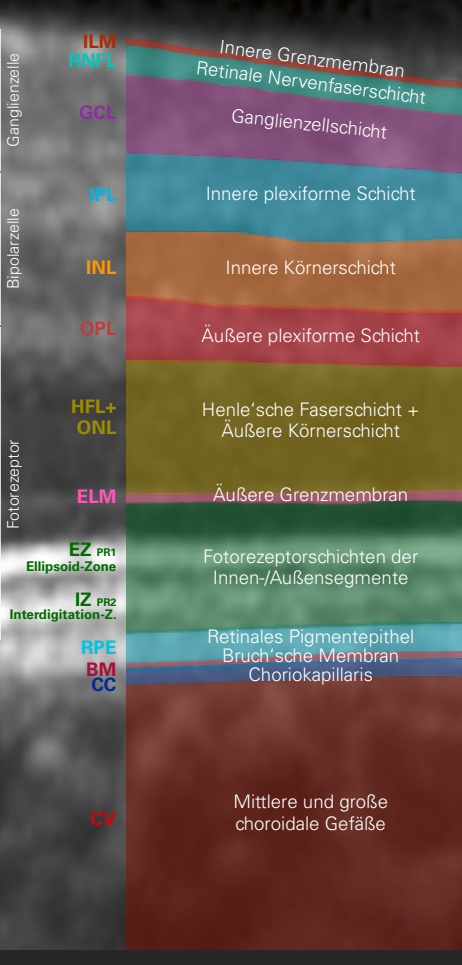

Vaskuläre Slabs

Namen und Abkürzungen

Glaskörper			
NFLVP	SVC Oberflächl. Gefäß-Komplex		Netzhaut Äußere Netzhaut
SVP	DVC Tiefer Gefäß-Komplex		
ICP			
DCP			
AC Avaskulärer Komplex		Netzhaut Äußere Netzhaut	
Choriokapillaris			
Mittlere und große Choroidale Gefäße			
		Aderhaut	

OCT-Angiografie-Bilder



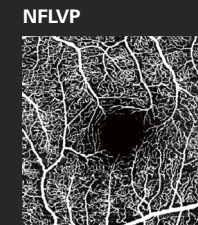

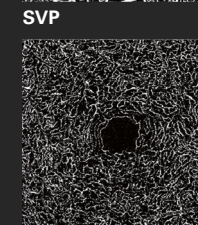

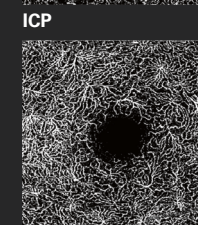

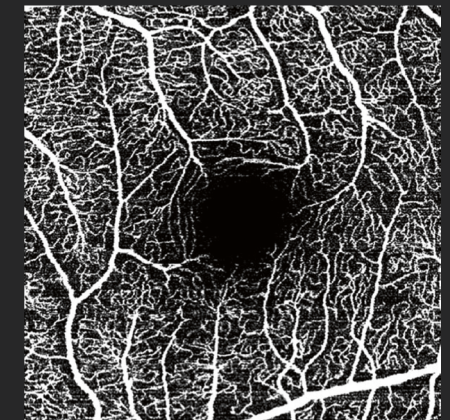

← Fovea

Sehnervenkopf →



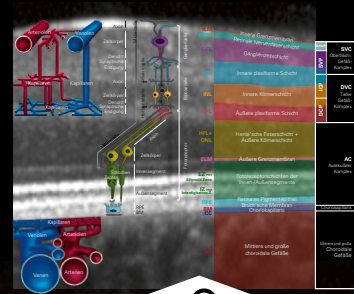

Weiterführende Lernmaterialien und Online-Kurse finden Sie hier

www.he-academy.com